

Distal Radius Fractures: Rehabilitative Evaluation and Treatment

PDH Academy Course #OT-????
5 CE HOURS

Image 1

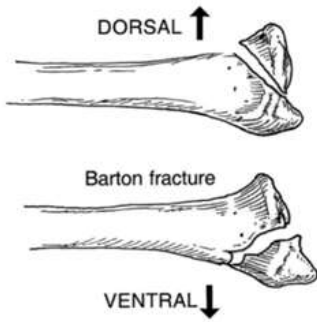

Image 2

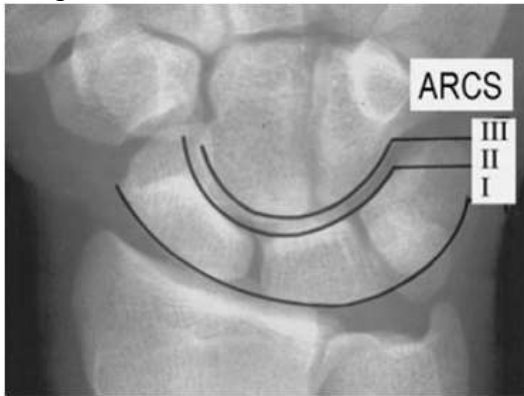

Image 3



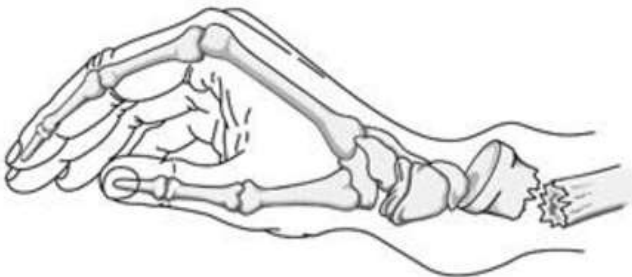

Image 4

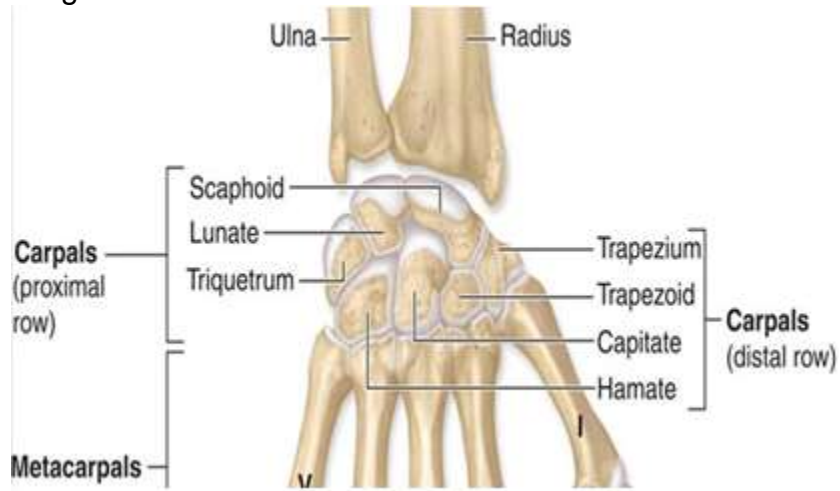

Image 5

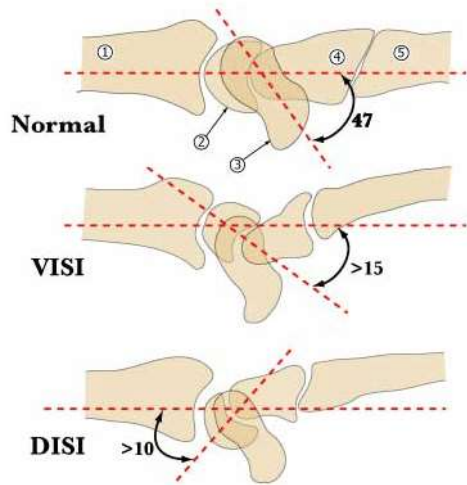

Image 6



Image 7



Image 8



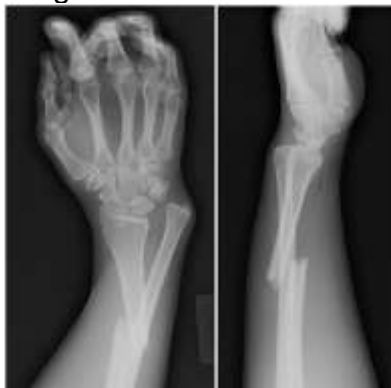

Image 9



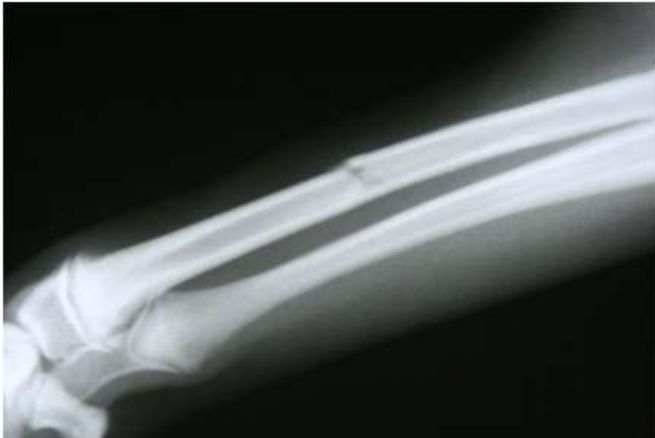

Image 10



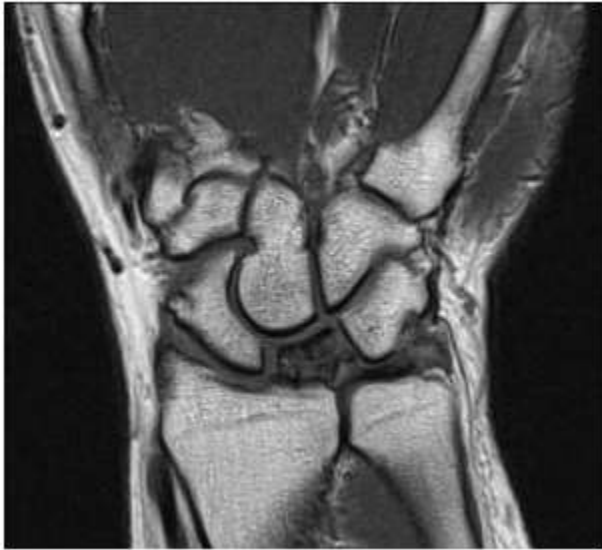

Image 11

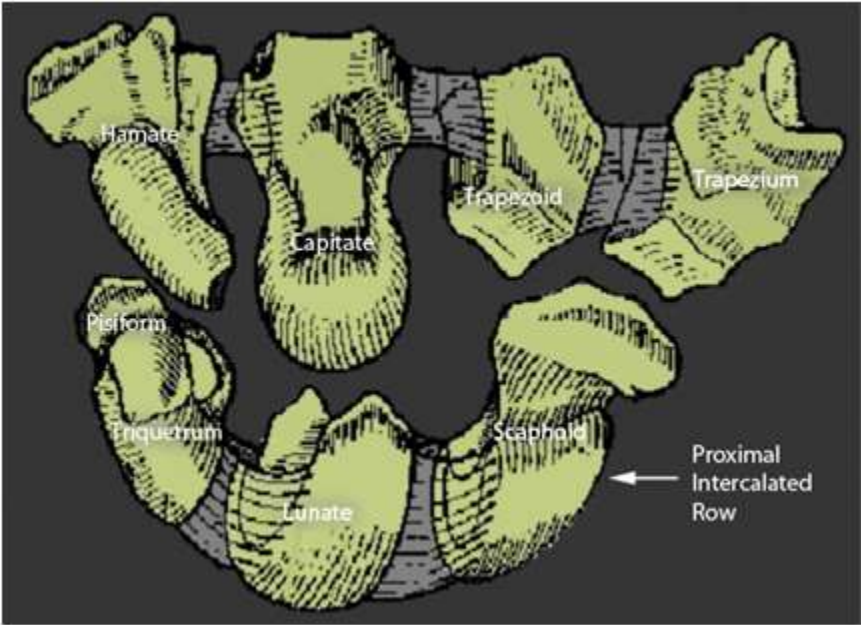

Image 12

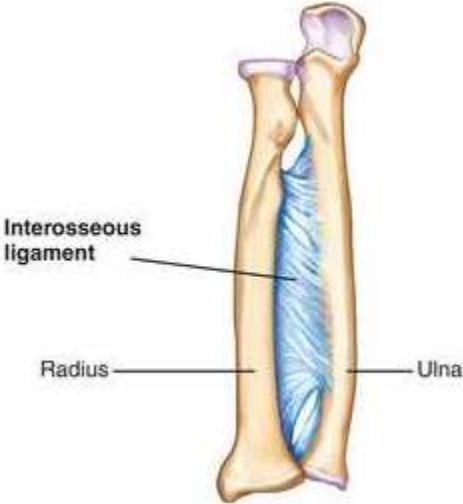

Image 13

- Type: Uniaxial pivot joint.
- Articulating surfaces
 - Circumference of the radial head
 - Fibro-osseous ring formed by ulnar radial notch & annular ligament

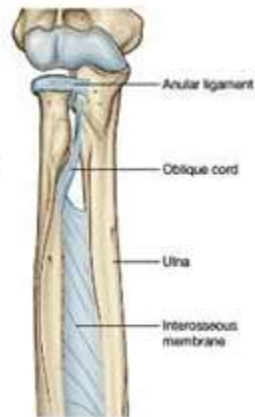

Image 14

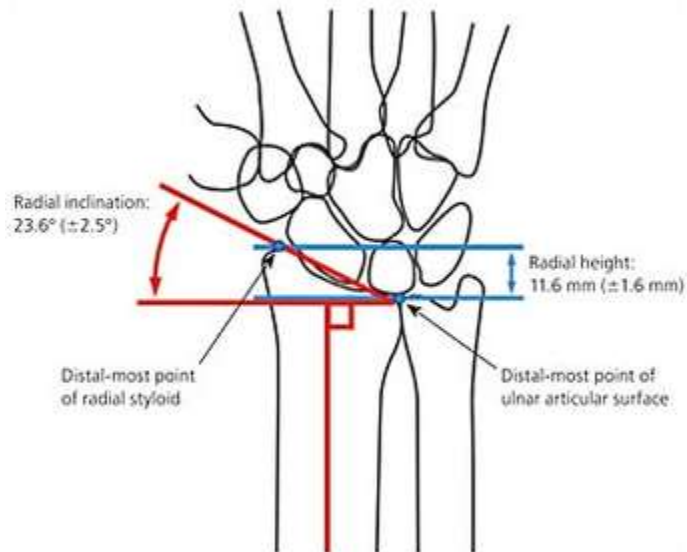

Image 15

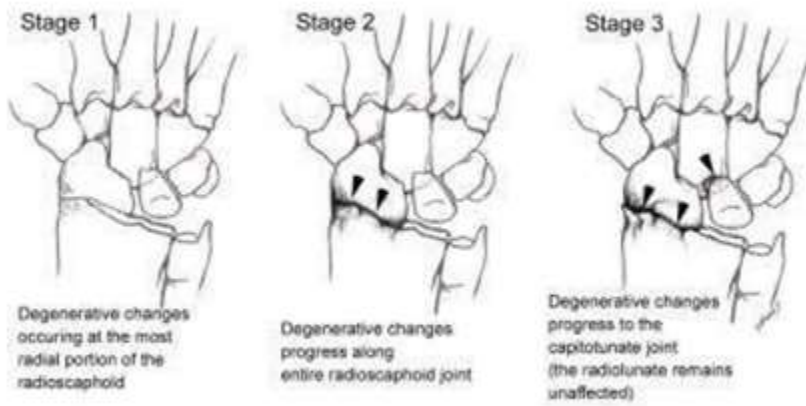

Image 16



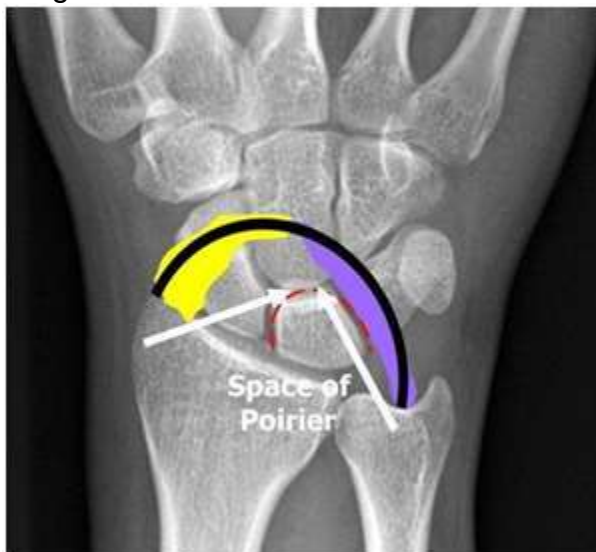

Image 17

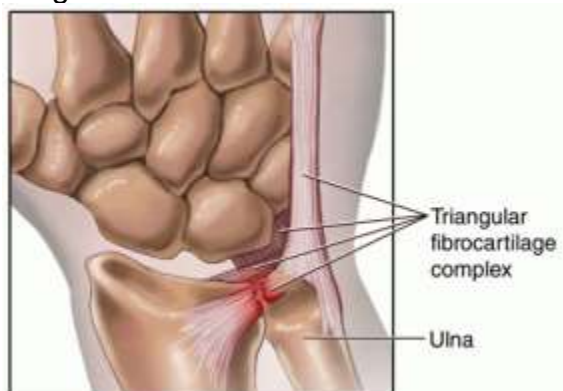

Image 18

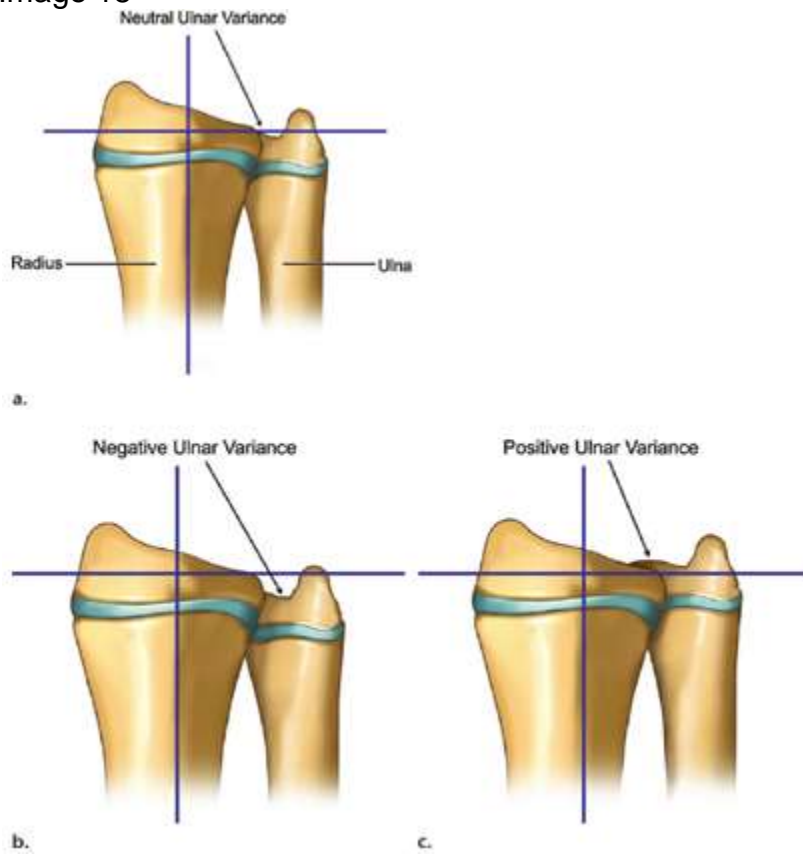

Image 19

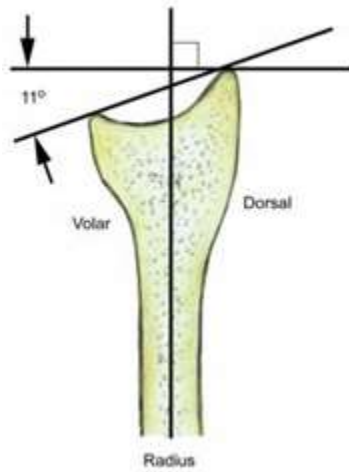

Image 20



Image 21



Image 22



Image 23



Image 24



Image 25



Image 26



Image 27



Image 28



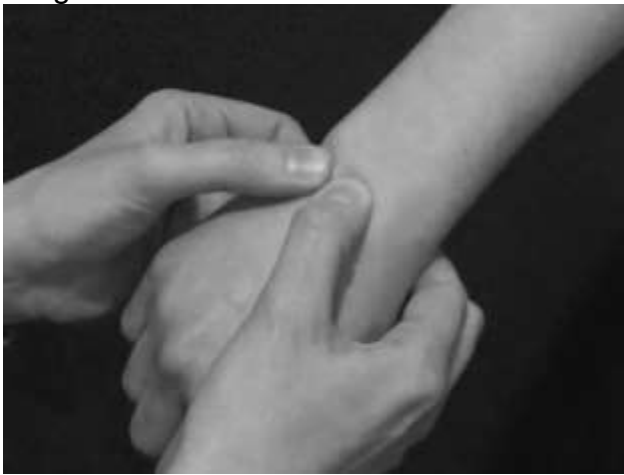

Image 29



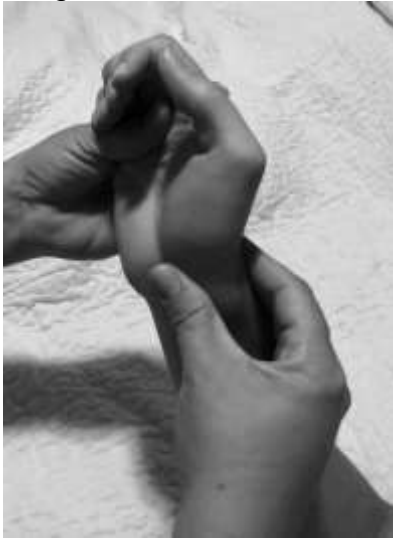

Image 30



Image 31

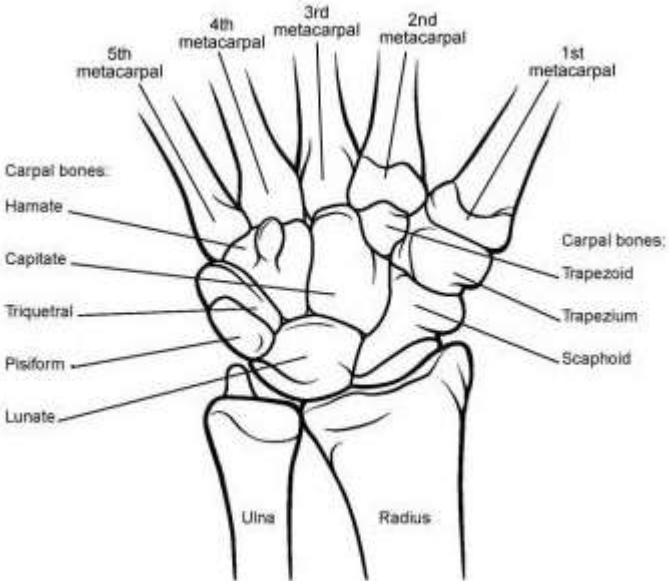

Image 32



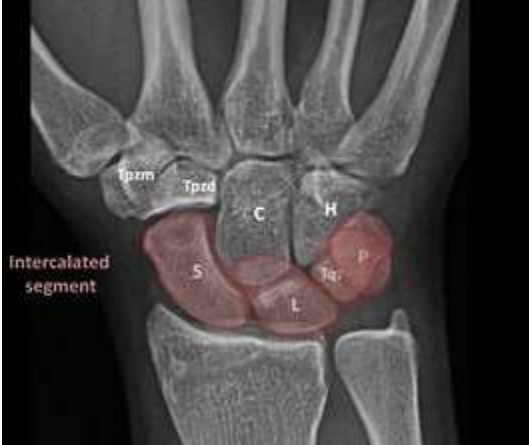

Image 33



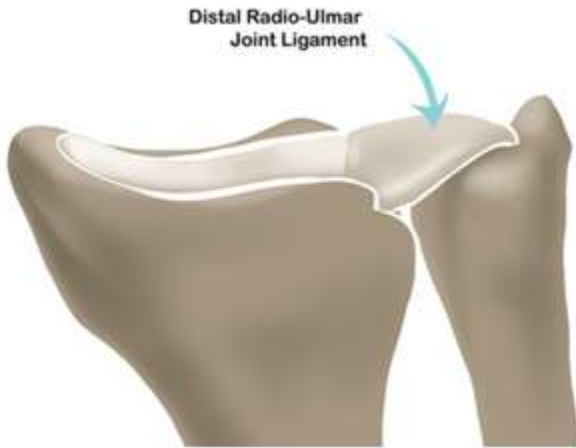

Image 34

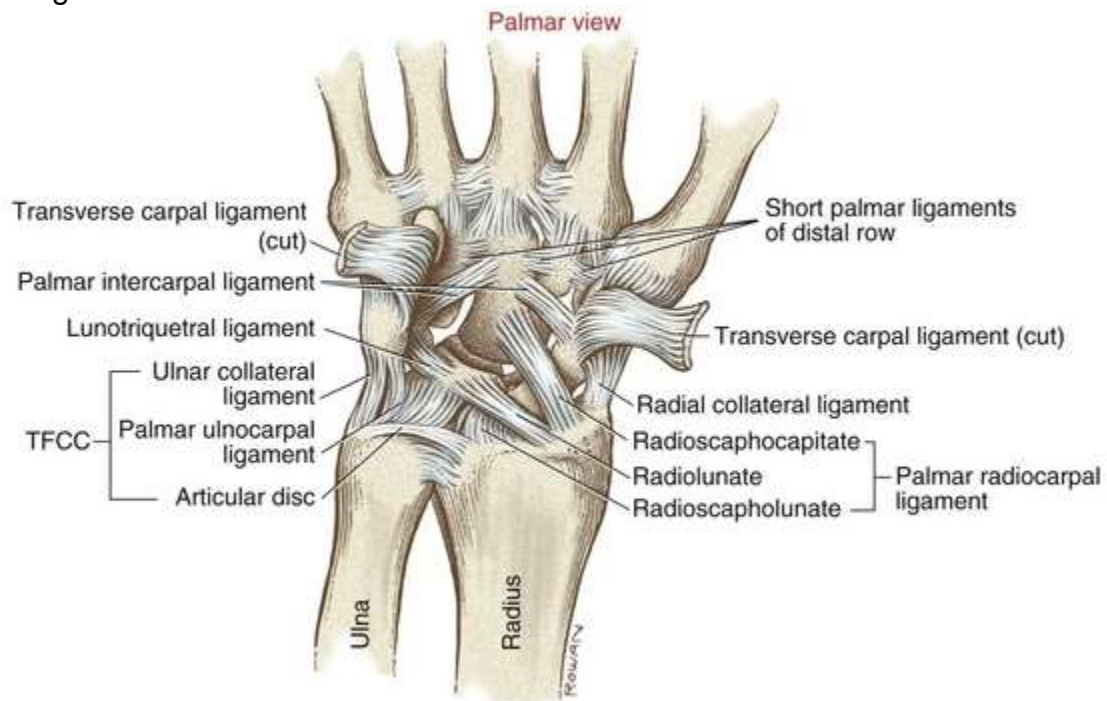

Image 35

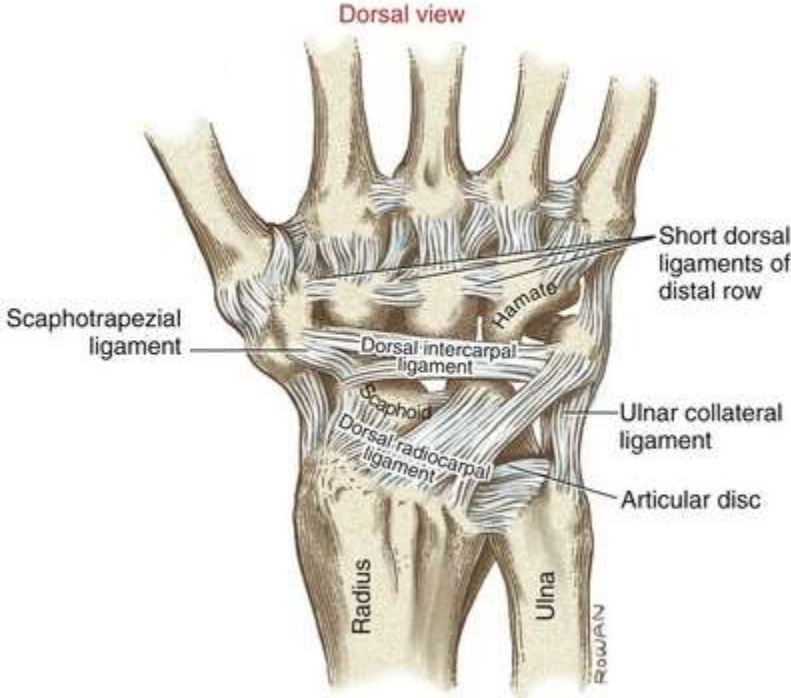

Image 36

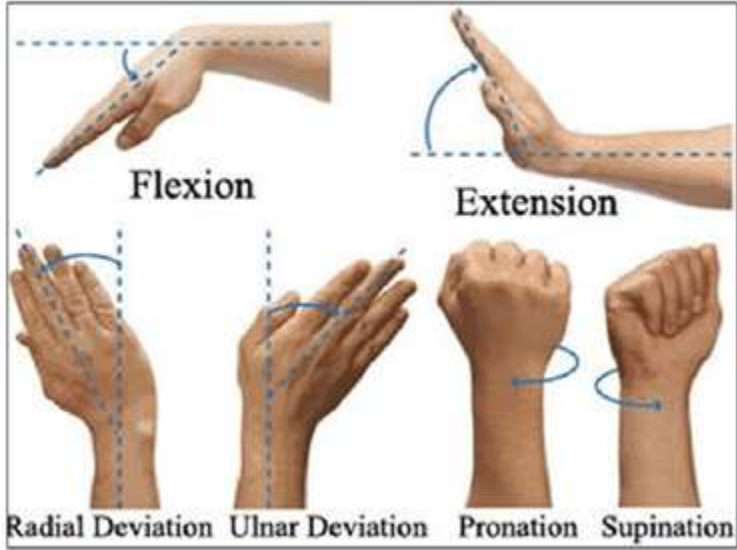

Image 37



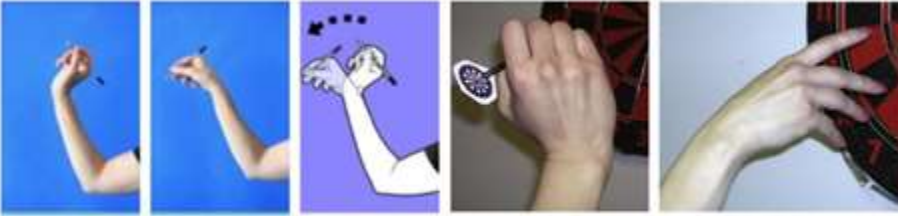

Image 38

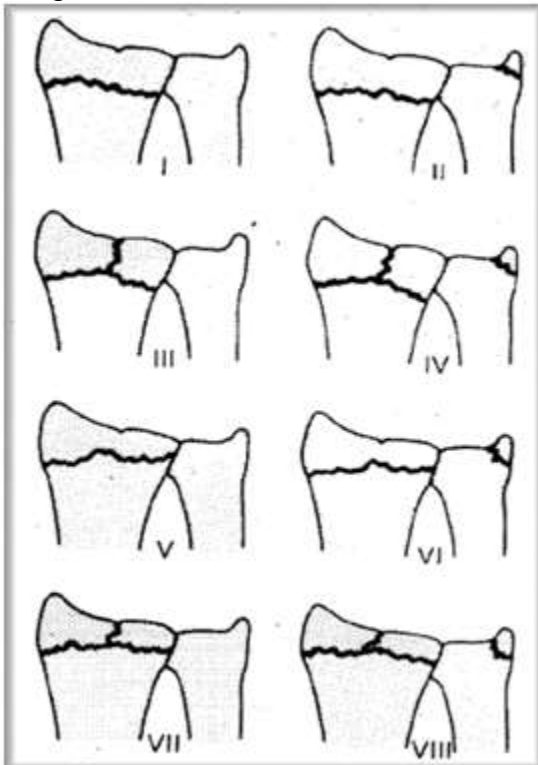

Image 39

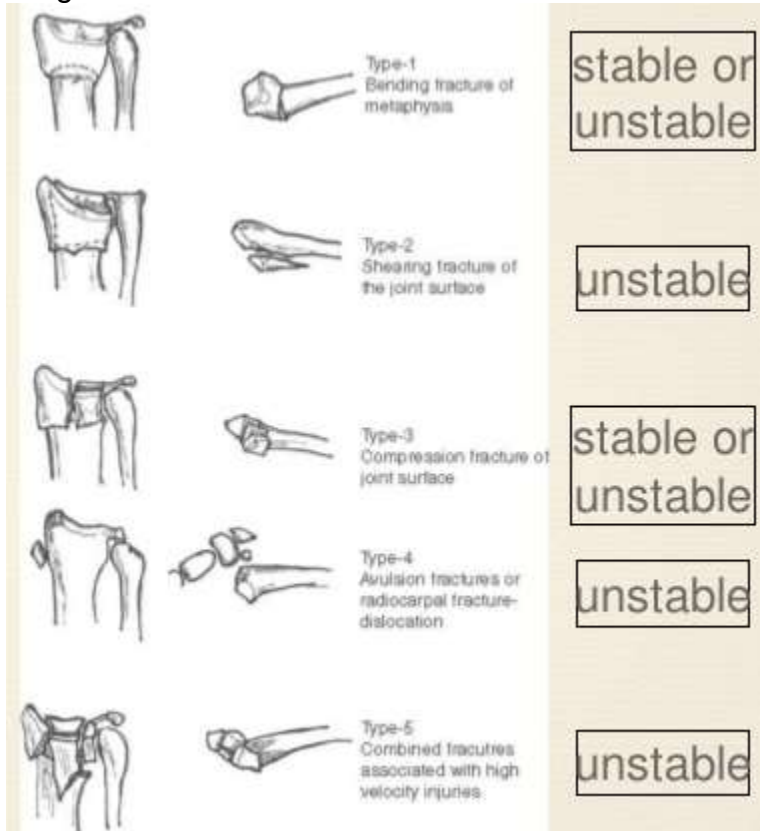

Image 40



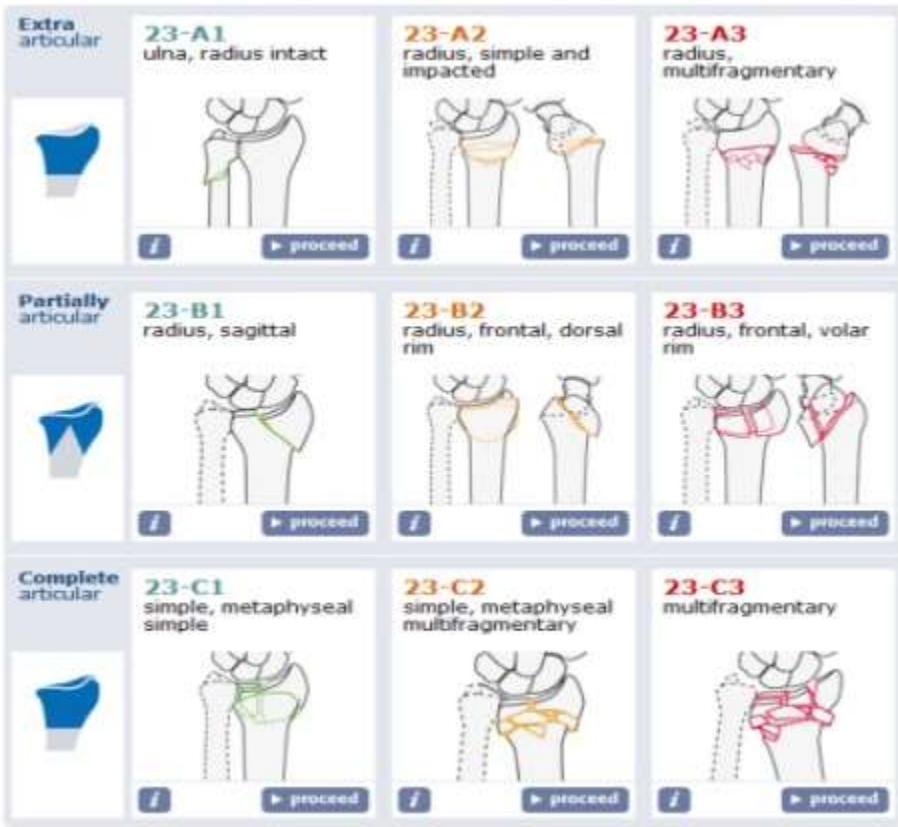

Image 41



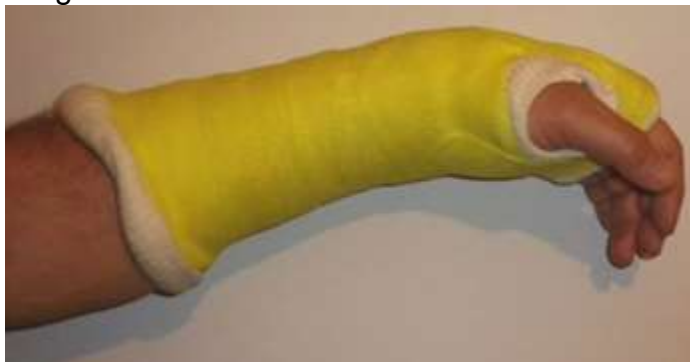

Image 43



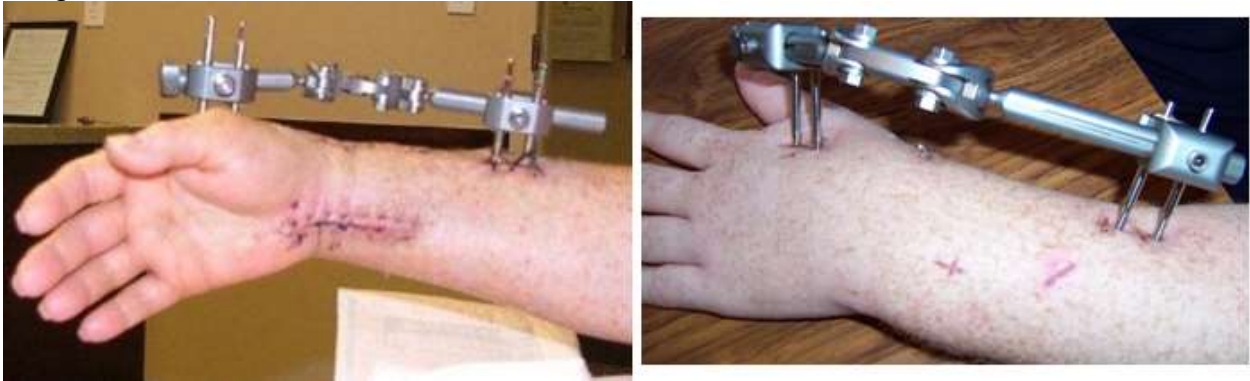

Image 43



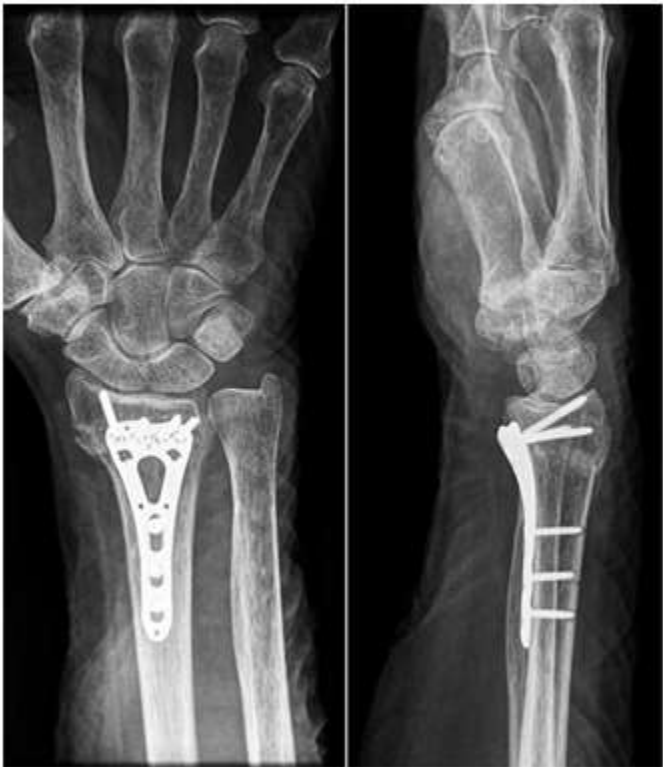

Image 44

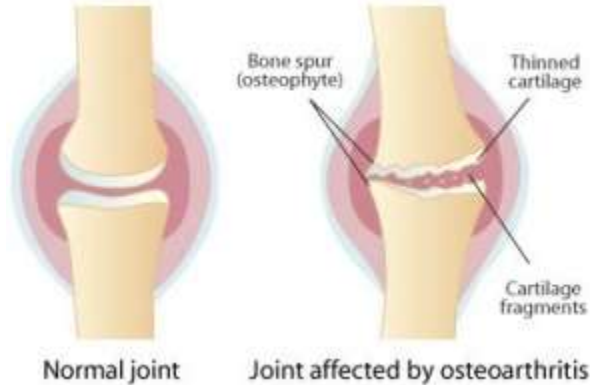

Image 45



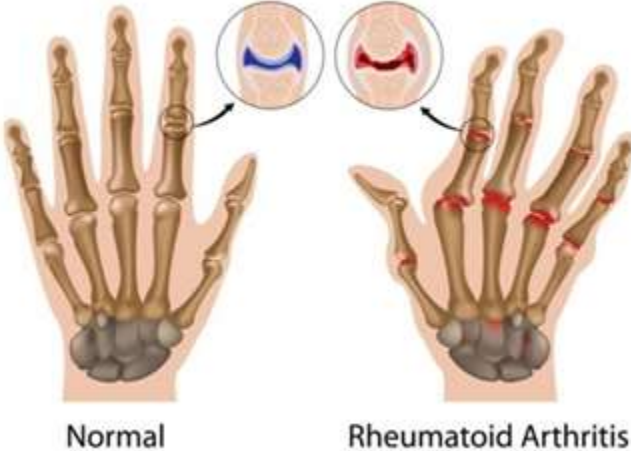

Image 46

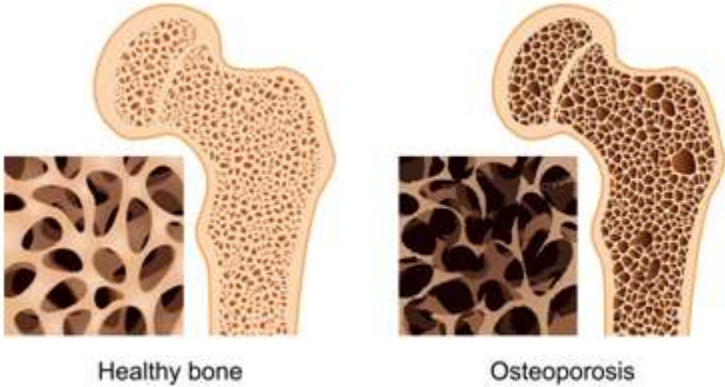

Image 47



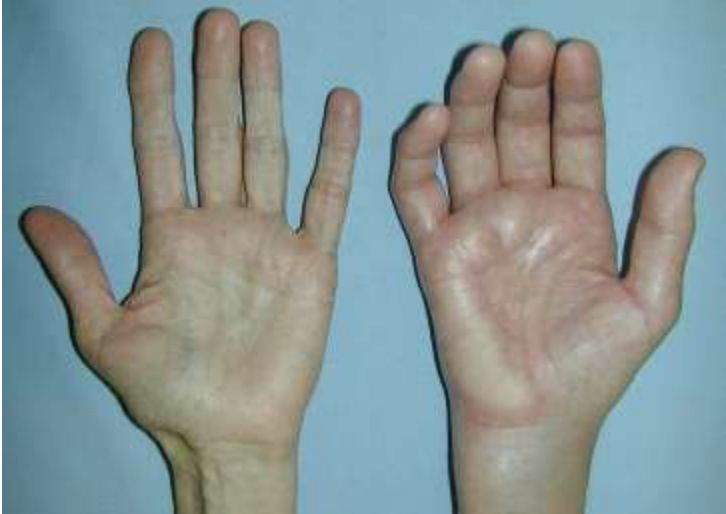

Image 48

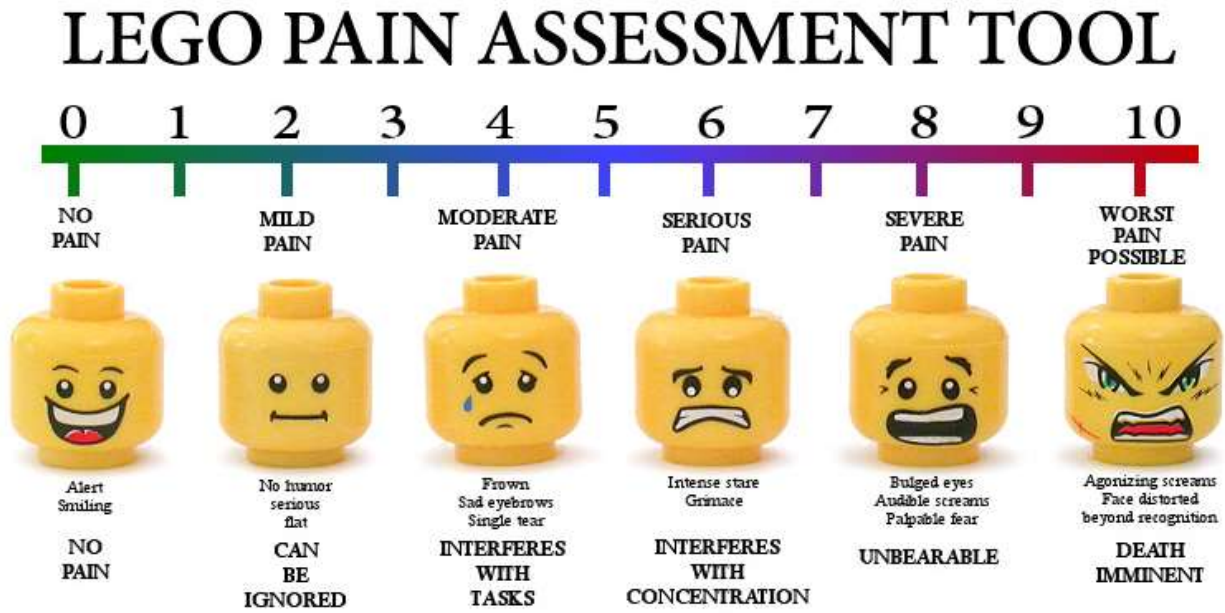

Image 49



Image 50

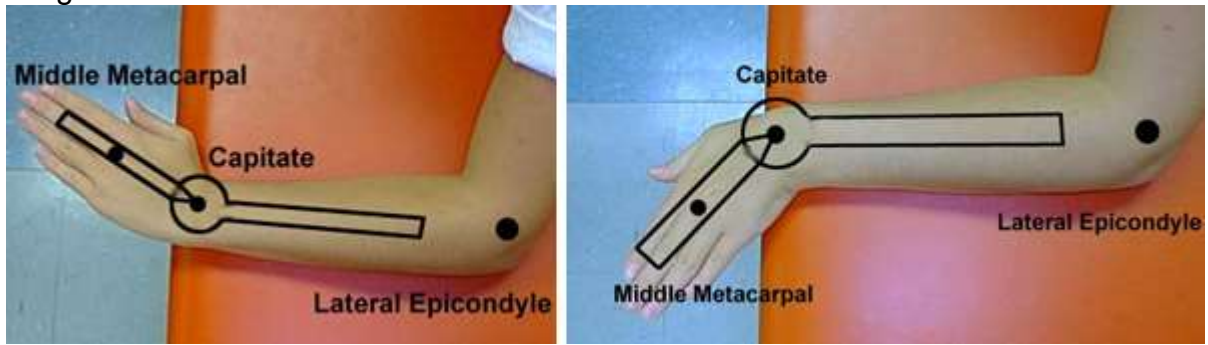

Image 51



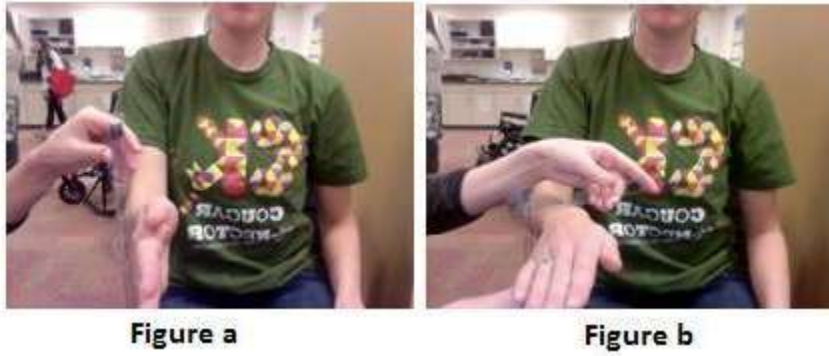

Image 52



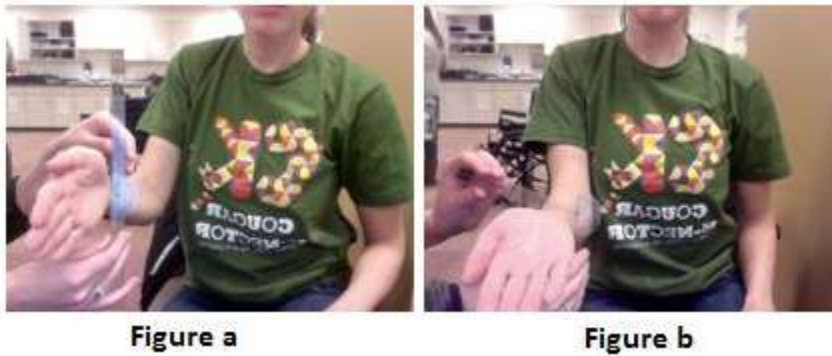

Image 53



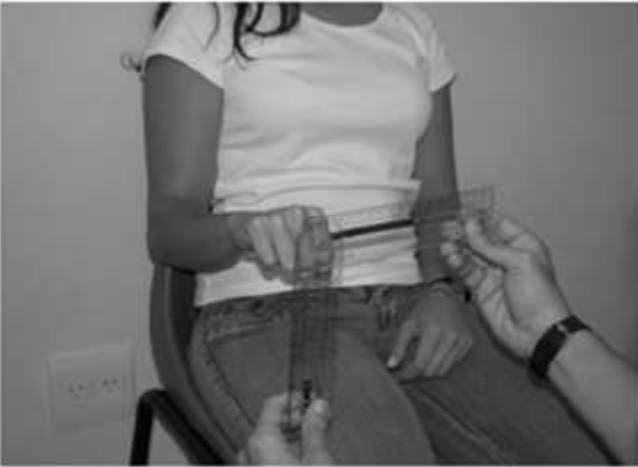

Image 54

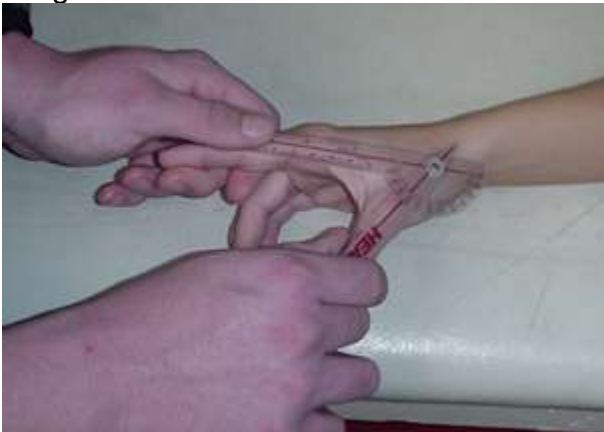

Image 55



Image 56



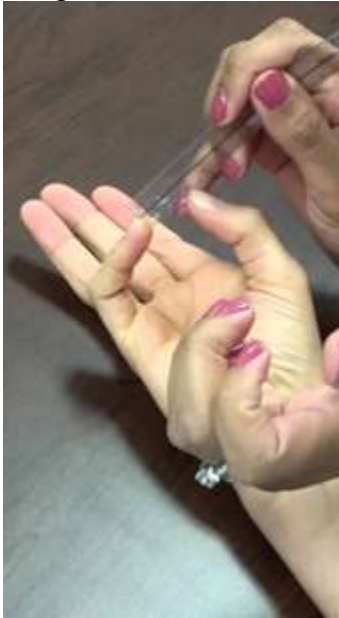

Image 57

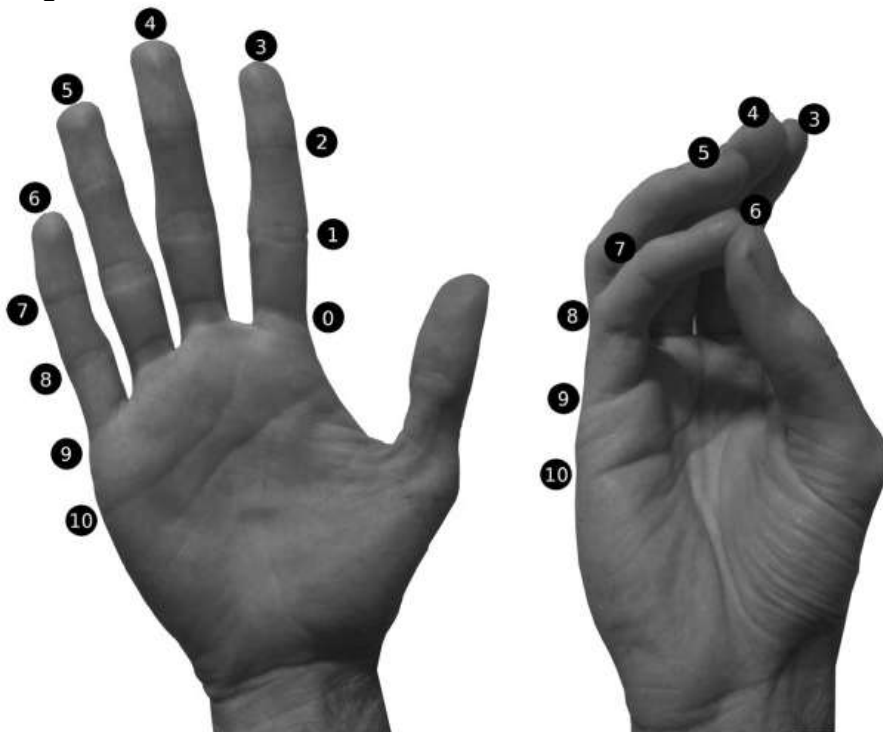

Image 58

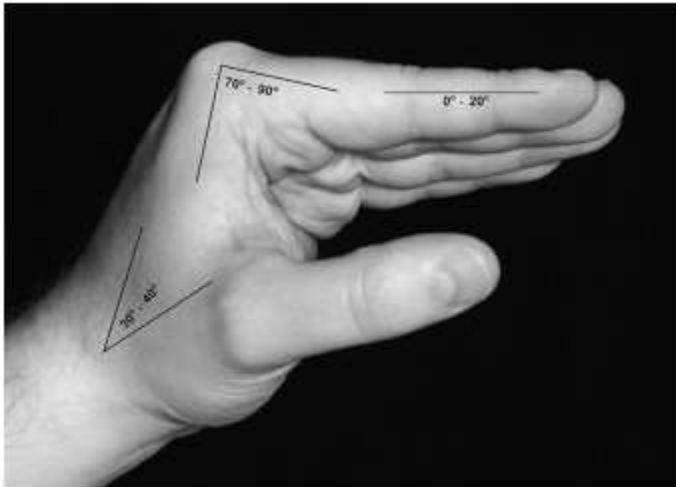

Image 59



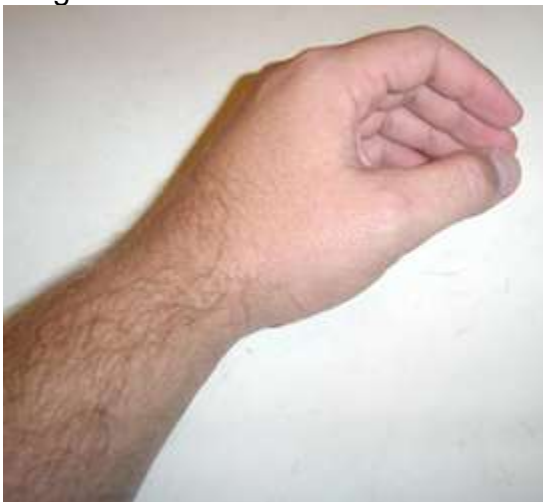

Image 60



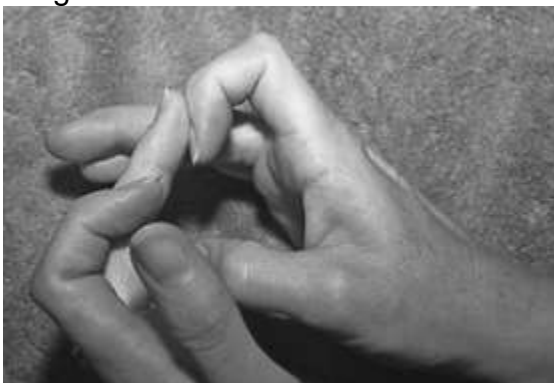

Image 61



Image 62



Image 63

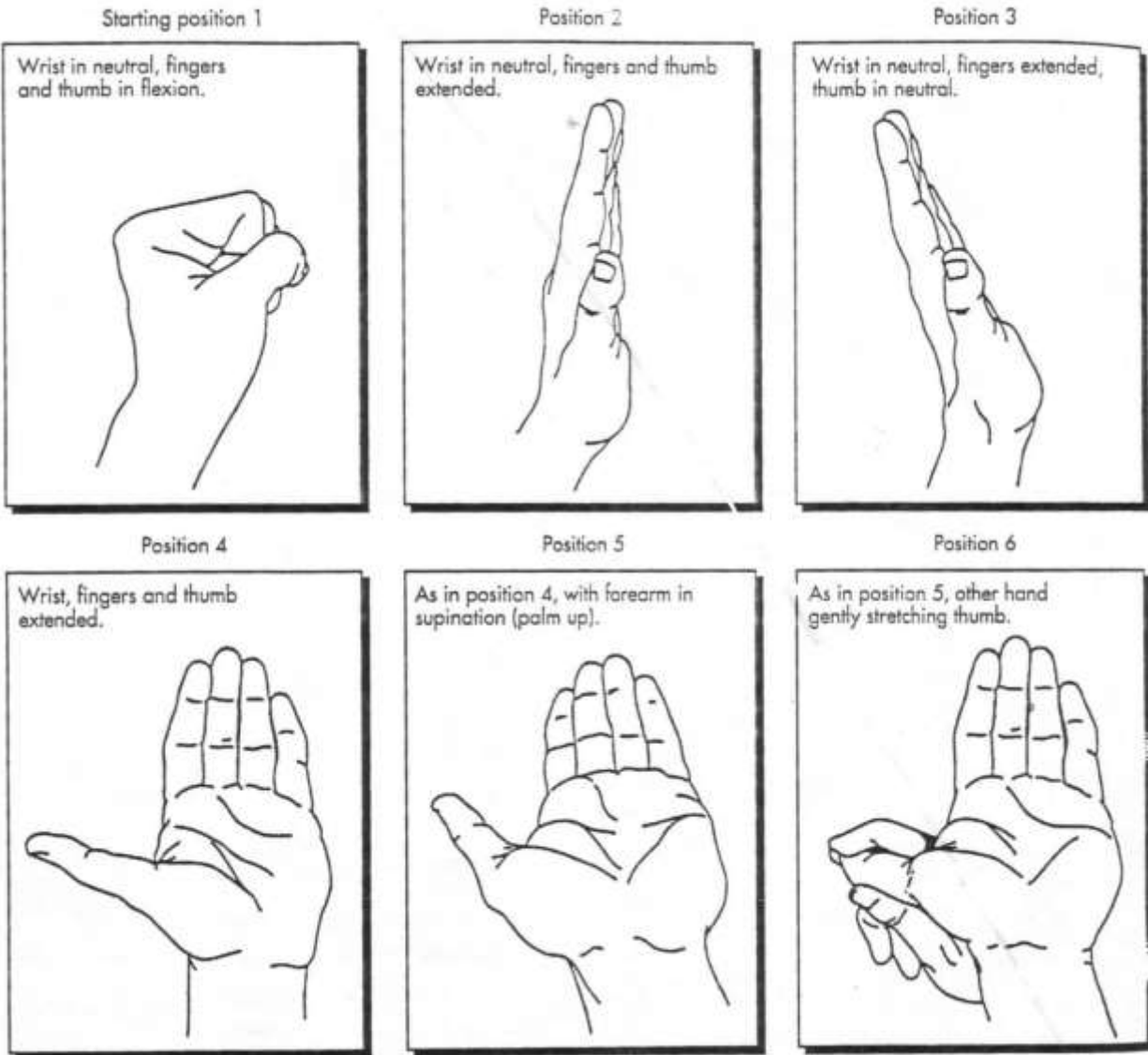

Image 64

Image 65



Image 66



Image 67



Image 68



Image 69

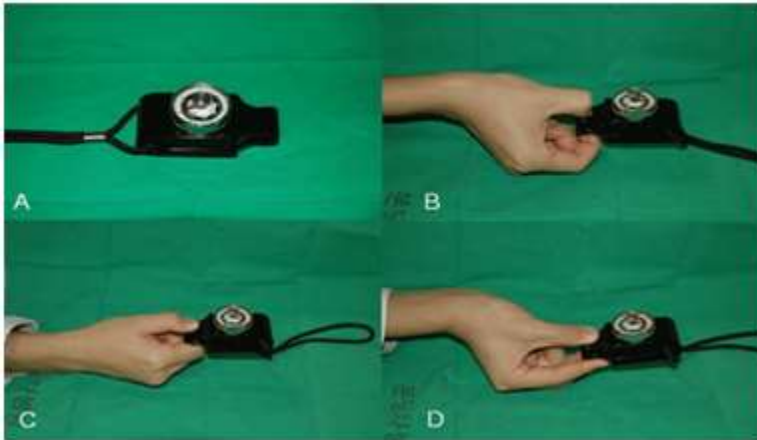

Image 70



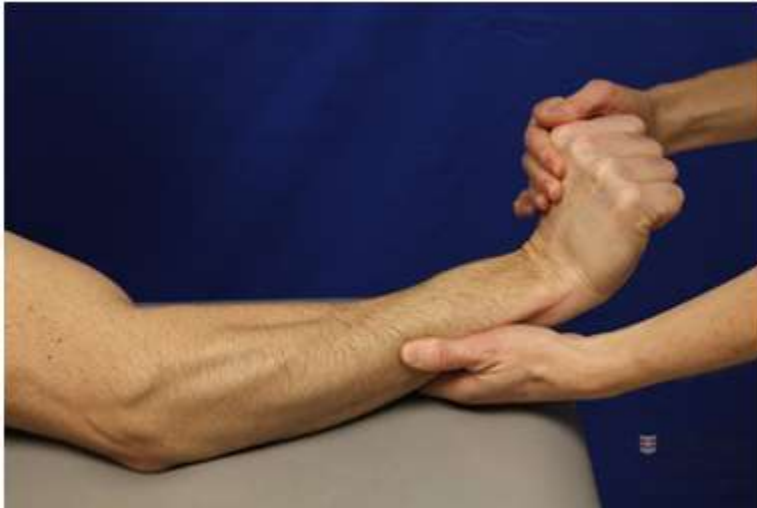

Image 71

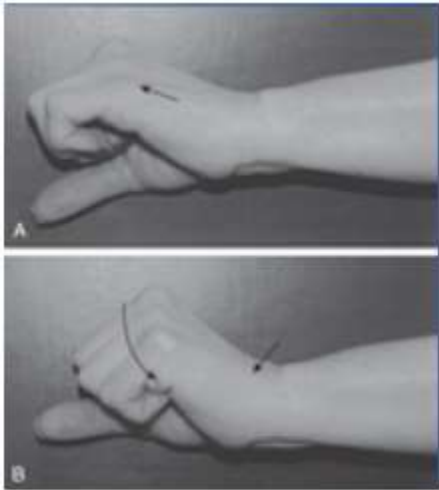

Image 72

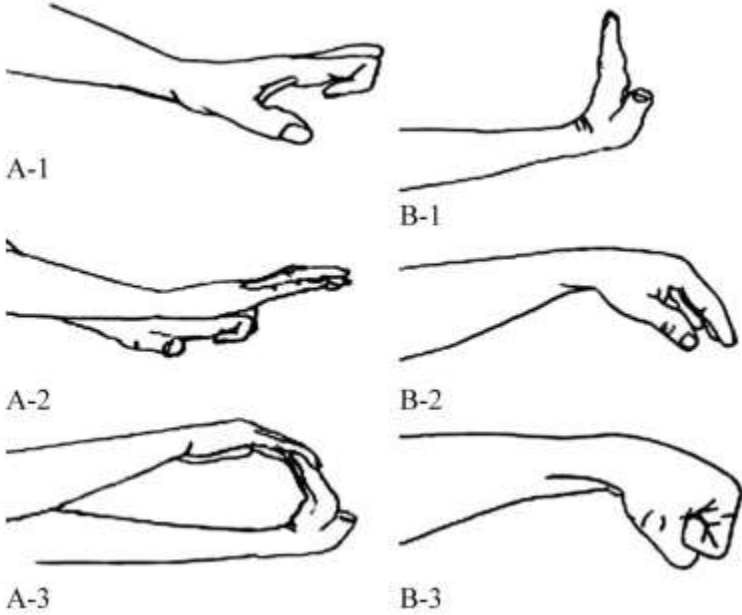

Image 73



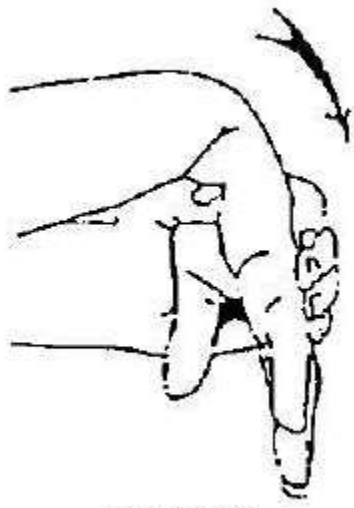

Extensor Stretch



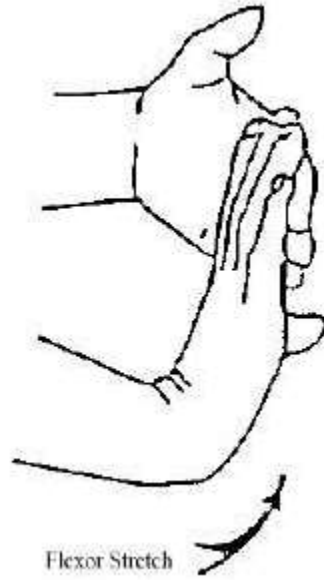

Flexor Stretch

Image 74



Image 75



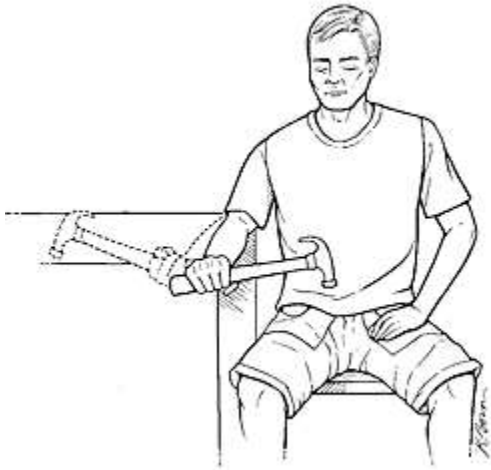

Image 76



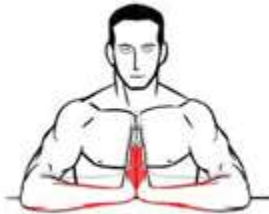

Image 77



Image 78



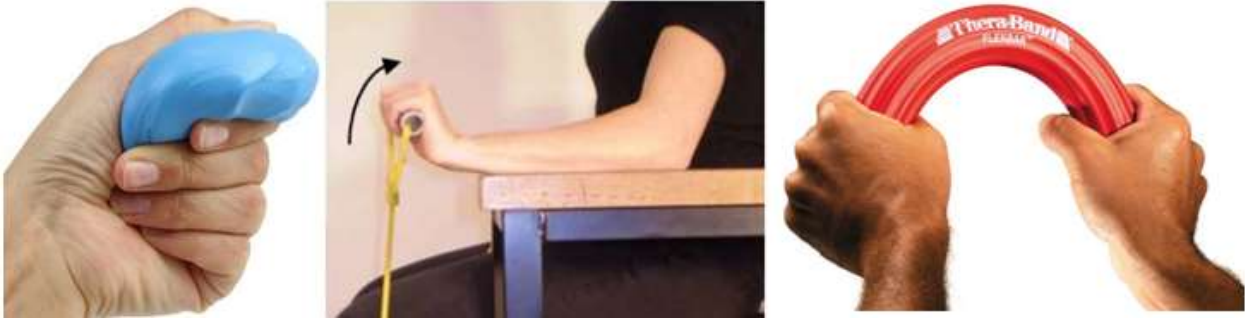

Image 79



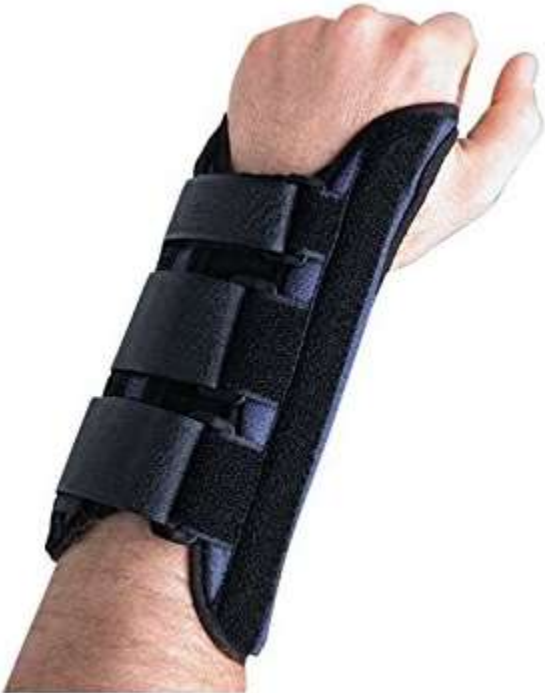

Image 80



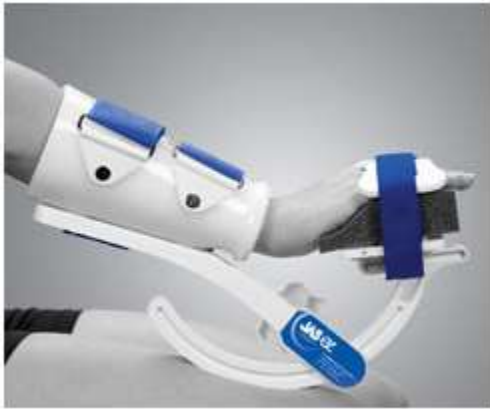

Image 81



Image 82



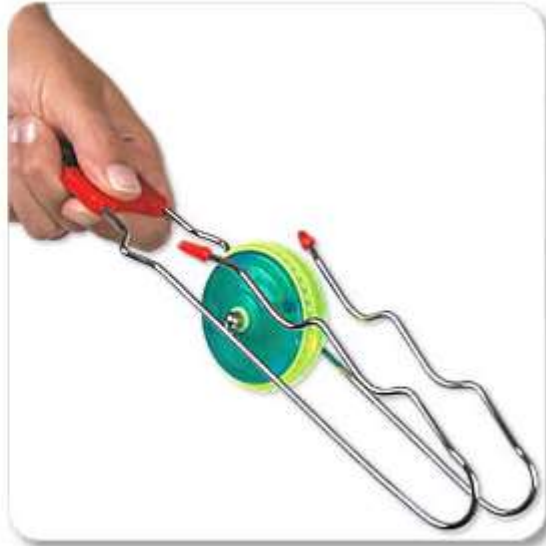

Image 83

